

Assessment of Prognostic Value FOXA1 Expression in Breast Carcinoma after Neoadjuvant Chemotherapy: Immunohistochemically Study

Abd Ellatif M. Elbalshy^a, Nihal S. Zafer^a, Ashgan Abo Sarha^b, Naglaa M.Elshazly^b

Abstract:

of Medicine Benha University, Egypt. tur ^b Pathology Department, Medical Research Institute, Alexandria University, Egypt. rec

^a Pathology Department, Faculty

Alexandria Oniversity, I

Corresponding to: Dr. Naglaa M.Elshazly. Pathology Department, Medical Research Institute, Alexandria University, Egypt.

Email: naglaaelshazly@gmail.com

Received:30 November 2023

Accepted:5 July 2024

Background: Breast carcinoma is the most common malignant tumor and the leading cause of carcinoma death in women. Aim and objectives: to determine the expression of FOXA1 in breast carcinoma, to correlate the expression of FOXA1 with hormonal receptors (ER and PR), Her2\neu, Ki67and pathological response to chemotherapy. Patient and method: This retrospective study was carried on 100 controlled, selected cases included seven cases with bilateral breast cancer, eighty-six cases IDC, five cases ILC, ductal carcinoma insitu (DCIS) was three cases, medullary carcinoma three case, two cases papillary and one case tubular. Fifty-six cases of the total cases with positive axillary lymph nodes metastasis. It was performed on formalin-fixed paraffin-embedded tissue blocks of specimens, collected from Pathology Department, Faculty of Medicine, Benha University, from the years (2013-2019). Result: Concerning the pathological response was found that, FOXA1 was positive in forty-four (44) out of fifty (50) cases with complete pathological response, twenty-seven (27) out of thirty-seven (37) cases with partial pathological response and seven (7) cases out of thirteen (13) cases with no pathological response. While for (ER), (89) cases are positive out of them (74) case FOXA1 positive, and (PR), (80) cases positive, FOXA1 positivity (68) out of them, however Her-2\neu negative cases were (48) from them (41) case are FOXA1 positive. For Ki-67, fourteen (14) cases

show low scoring, while (31) cases has intermediate score and (55) cases has high scoring, FOXA1 positivity out of them (14, 31, 33 cases respectively). **Conclusion:** FOXA1 is a marker of good prognosis in breast cancer as FOXA1 expression associated with complete pathological response, positive hormone receptors and low-intermediate Ki67.

Key words: FOXA1, Breast carcinoma, Pathological response, Hormonal receptors, prognosis.

Introduction

Breast carcinoma is the most common malignant tumor and the leading cause of carcinoma death in women, with more than 1.000,000 cases occurring worldwide annually ^(1,2).

Estrogen receptor expression is an important prognostic and predictive factor in breast cancer. Patients with tumours that express ER have a longer disease-free interval and overall survival than patients with tumours lacking ER expression $^{(3)}$. However, not all ER-positive breast cancers behave alike. Knowing why and how some ER-positive breast cancers behave differently than others are important for both research and clinical viewpoint⁽⁴⁾. FOXA1, also named hepatic nuclear factor 3a (HNF3a), is a member of Forkhead box winged-helix transcription factor family ^(5,6). It is recognized as a pioneer factor for estrogen receptor (ER) to influence its combination with DNA in estrogen receptor (ER) positive breast cancer patients ⁽⁶⁾.

Recent study proved FOXA1 expression can independently predict chemosensitivity of estrogen receptor (ER) positive breast cancer patients ⁽⁷⁾ And other suggested low FOXA1 expression to be associated with a good response to neoadjuvant chemotherapy in luminal Her-2\neu -negative breast cancer ⁽⁸⁾.

The aim of the work was to determine the expression of FOXA1in breast carcinoma, to correlate the expression of FOXA1with other established prognostic parameters of breast cancer (Estrogen, Progesterone receptors, Her2\neu and Ki67) and to correlate the expression of FOXA1with pathological response to neoadjuvant chemotherapy.

Patient and method:

This retrospective study was carried on 100 cases included seven cases with bilateral breast cancer (each considered as one case), eighty-six cases invasive ductal carcinoma(IDC), five cases invasive lobular carcinoma (ILC), ductal carcinoma insitu (DCIS) was three cases, medullary carcinoma three case, two cases papillary and one case tubular. Fifty-six cases of the total cases with positive axillary lymph nodes metastasis. It was performed on formalin-fixed paraffin-embedded tissue blocks of specimens, collected from Pathology Department, Faculty of Medicine, Benha University, from the 2013 to 2019.

Method: All the studied breast carcinoma patients received the same protocol of neoadjuvant chemotherapy (NACT). All cases underwent surgery 4 weeks after the completion of NACT, either Modified Radical Mastectomy (MRM) or conservative breast surgery (CBS) with or `without axillary clearance and sentinel lymph node. The patient with bilateral carcinoma underwent bilateral Lastly mastectomy. all the breast carcinoma patients received radiotherapy (all cases same protocol). Serial 5 µm thick paraffin sections were subjected to the following studies, Routine(H&E) stain, for diagnosis of breast lesion, histological grading of tumors and evaluation of axillary LN metastasis, Routine ER, PR, Her2\neu and KI-67 Immunohistochemical FOXA1 staining and Immunohistochemical staining; one to two drops of the primary monoclonal FOXA1(1:450, antibody DAB plus: DAKO Glostrup, Denmark) prediluted at 1:100 were applied to one section of every case. Slides were incubated in humid chamber for 20 minutes. at room temperature.

Interpretation of immunohistochemical results for FOXA1: (Table 1)

Evaluation of FOX1 expression: According to the results of the present study the normal breast tissue showed nuclear FOXA1. On the other hand, cytoplasmic or both cytoplasmic and nuclear FOXA1 staining was identified in the tumour cells. FOXA1 expression was scored by histoscore procedure, which based on a semi-quantitative scoring system, where the cut off value for FOXA1 positivity was validated, the numeric final score was generated by the multiplication of percentage and degree of intensity of nuclear expression (scoring = percentage \times intensity)⁽⁹⁻¹¹⁾.

The percentage of positive cells was categorized as follows:

0 point: no nuclear expression, 1 point: 1-20%, 2 points: 21-50% and 3 points: 51-100%.

The staining intensity was scored as follows: 1 point: weak intensity, 2 points:

1-20%

>50% 20-50%

20-50%

>50%

>50%

moderate intensity and 3 points: strong intensity.

Based on this semiquantitative scoring system (histoscore procedure); the FOXA1 scoring (percentage \times intensity) interpreted as follow: [Table 1]

- 1. Scores between 0 and 1 were classified as negative
- 2. Scores ≥ 2 to a maximum of 9 were considered positive.

Points

3

3

4 6

6

9

FOXA1 expression	The percentage of positive cells	The staining intensity			
Negative (0)	0	-			
Negative (0)	1-20%	Weak stain			
	1-20%	Moderate stain			
C = = = = (+1)	20-50%	Weak stain			
Score (+1)	1 000/	с, · ·			

Table 1: Showing interpretation of FOXA1 expression.

Statistical analysis of the data

Data were analyzed using SPSS software version 18.0, P value package is considered significant if < 0.05 at 95%. confidence interval . (SPSS. Chicago, IL, USA)⁽¹²⁾.

Results:

Score (+2)

Score (+3)

The current study included one hundred (100) cases (80%) with breast carcinoma all of them proved by core biopsy from the breast lesion to be positive for malignant cells and twenty-five (25) normal cases-control cases (20%) underwent reduction mammoplasty.

The study showed that Ductal carcinoma insitu (DCIS) was three (3) cases (3%), Invasive Ductal Carcinoma (NST) IDC was eighty-six (86) cases (86%), six (6) cases (7%) were found to be grade I, sixtyseven (67) cases (77.9%) were grade II and thirteen (13) cases (15.1%) were grade III, Invasive lobular carcinoma ILC was five (5) cases (5%), Medullary carcinoma was three (3) case (3%), Papillary carcinoma was two (2) case (2%) and Tubular carcinoma was one (1) case (1%) (Table 2).

Strong stain

Weak stain

Strong stain

Strong stain

Moderate stain

Moderate stain

As regarding the results of FOXA1 positivity, twenty-two (22) cases (22%) were negative and seventy-eight (78) cases (78%) were positive. Different degrees of positivity were observed in the cancer cases. According to the scoring system selected for interpretation of FOXA1 expression the following results were obtained: Eleven (11) cases (11%) FOXA1(+), thirty-six (36) cases (36%)FOXA1 (++) and thirty-one (31) cases (31%) FOXA1 (+++). In tumour tissue, FOXA1 was expressed in the nucleus of cancer cells. In addition, some cells exhibited both nuclear and cytoplasmic FOXA1 positivity especially after neoadjuvant chemotherapy (Table 3. Figure 4-7).

Regarding FOXA1 expression and pathological response, this study revealed

that FOXA1 was positive in forty-four (44) out of fifty (50) cases having complete pathological response and twenty-seven (27) out of thirty-seven (37) cases with partial pathological response, whereas only seven (7) cases out of thirteen (13) cases with no pathological response showed FOXA1 positivity. In the former group: two (2) cases FOXA1 positivity was weak (+1), while in twentytwo (22) cases FOXA1positivity was moderate (+2) and in the remaining twenty (20) cases FOXA1 positivity was strong (+3). FOXA1 expression showing a positive statistical significance (p<0.019*) (Table 4).

Table 2: H	Histopathological	types of breast	carcinoma.
------------	-------------------	-----------------	------------

Histopathological characters	Frequency	Percent
Types of breast carcinoma	100	100
DCIS	3	3
IDC(NST)	86	86
GI	6	7
GII	67	77.9
GIII	13	15.1
Invasive lobular	5	5
Medullary carcinoma	3	3
Papillary carcinoma	2	2
Tubular carcinoma	1	1

Table 3: Distribution of FOXA1 among the studied cases.

FOXA1	Frequency	Percent		
Negative	22	22		
Positive	78	78		
+	11	11		
++	36	36		
+++	31	31		
Total	100	100		

Table 4: Relationship between immunohistochemical FOXA1 expression and pathological response.

	No of oppor	FOXA1positive (n = 78)				
	No. of cases	No.	%	+1	+ 2	+ 3
Pathological response						
No	13	7	9.0	3	2	2
Partial	37	27	34.6	6	12	9
Complete	50	44	56.4	2	22	20
P value		0.019^{*}			0.008^{*}	

p value for association between different categories

*: Statistically significant at $p \leq 0.05$

Table 5: Relationsh	ip between FOXA1	expression and	Her-2\neu ex	pression.
---------------------	------------------	----------------	--------------	-----------

Her-2\neu expression	No. of oppos	FOXA1 positive (n =78)				
	No. of cases	No.	%	+	+ +	+ + +
Negative	48	41	52.6	6	15	20
Positive	52	37	47.4	5	21	11
P value		${}^{\rm MC}p = 0.085$		${}^{\rm MC}p = 0.09$	1	

MC: Monte Carlo p value for association between different categories *: Statistically significant at $p \le 0.05$

As regard hormonal receptors, this study showed FOXA1 expression was positive in four (4) out of eleven (11) ER negative cases; FOXA1 was weakly expressed (+1) in the four cases, while in the ER positive cases, seventy-four (74) out of eighty-nine (89) cases were FOXA1 positive divided as following: seven (7) cases weak thirty-six FOXA1 (+1), (36) cases moderate (+2) and thirty-one (31) cases showed strong FOXA1 positivity (+3), statistical analysis revealed that there was a highly significant association between ER positivity and FOXA1 expression $(p=0.002^*)$, while for PR, FOXA1 expression was positive in only ten (10) out of twenty (20) cases PR negative cases: where FOXA1 expression was weak (+1) in seven (7) cases, moderate (+2) in two (2) cases and strong (+3) in the remaining one (1) case. Whereas in PR positive cases sixty-eight (68) out of eighty (80) showed FOXA1 positivity; the expression was weak (+1) in four (4)cases, moderate (+2) in thirty-four (34) cases and strong (+3) in thirty (30) cases. [Table 24 and Fig. 54, 55] (Table 25, Figure82), with highly significant statistical association between the PR positivity and FOXA1 expression (p<0.002) (figure 1,2).

Concerning the Her2\neu expression, FOXA1 was positively expressed in fortyone (41) out of forty-eight (48) Her-2\neu neu negative cases; six (6) cases showed weak FOXA1 positivity (+1), fifteen (15) cases showed moderate FOXA1positivity (+2) and twenty (20) cases showed strong FOXA1 positivity (+3). Whereas in Her-2\neu positive tumours FOXA1was positive in thirty-seven (37) out of fiftytwo (52) cases; weak FOXA1 positivity (+1) was seen in five (5) cases, moderate (+2) in twenty-one (21) cases and strong (+3) in eleven (11) cases with no significant statistical association between Her-2\neu positivity and FOXA1 expression (p=0.091) (Table 5).

This current study showed that FOXA1 expression was positive in the all fourteen (14) cases with low KI-67 index where FOXA1 expression was moderate (+1) in four (4) cases, and strong (+3) in the remaining ten (10) cases. FOXA1 was expressed positively in the all thirty-one (31) intermediate KI-67 index cases, were FOXA1 positive divided as following: four (4) cases weak FOXA1 (+1), thirteen (13) cases moderate (+2) and fourteen (14)showed strong FOXA1 cases positivity (+3). Cases with high KI-67 index FOXA1 positive expression was in thirty-three (33) cases out of fifty-five (55) in which seven (7) cases showed weak FOXA1 positivity (+1), nineteen (19) cases showed moderate FOXA1positivity (+2) and seven (7) cases showed strong FOXA1 positivity (+3), statistical analysis revealed that there was a very high association between significant lowintermediate KI-67 index and FOXA1 expression (p=0.001*) (figure 3).

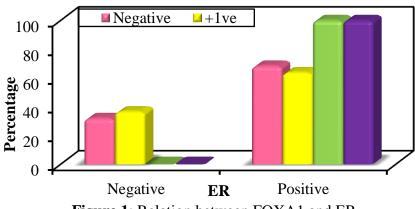

Figure 1: Relation between FOXA1 and ER

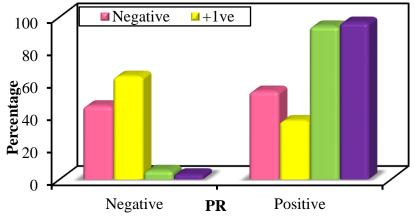

Figure 2: Relation between FOXA1 and PR

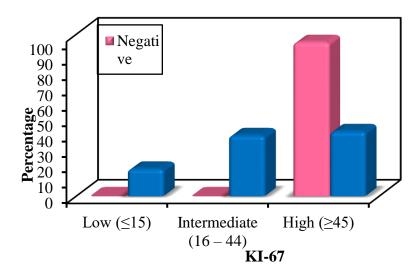

Figure 3: Relation between FOXA1 and KI-67

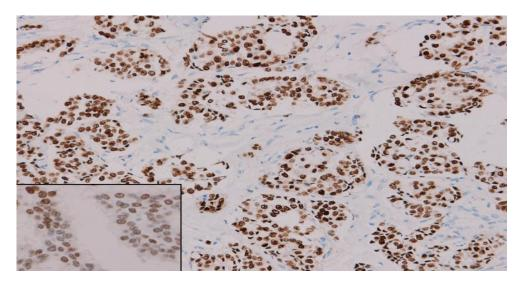

Figure 4: IDC grade II showing moderate (++) nuclear FOXA1immunostaining, core biopsy. (X100, InsetX400).

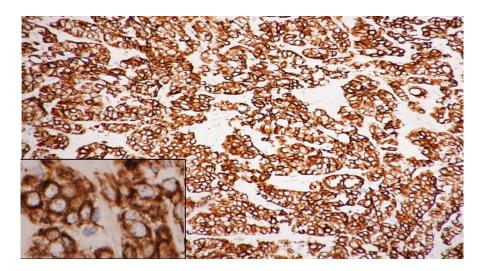

Figure 5: IDC grade II showing strong (++) nuclear FOXA1immunostaining, MRM. (X100, InsetX400).

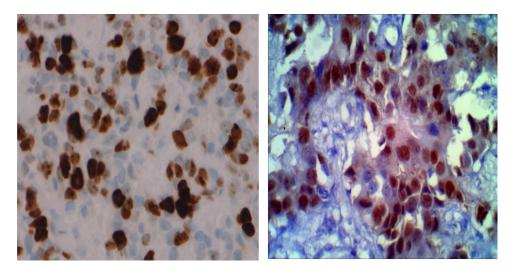

Figure 6: Strong (+3) cytoplasmic and nuclear FOXA1 immunostaining in grade II IDC, MRM. (X400).

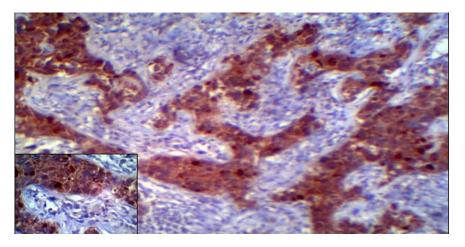

Figure 7: IDC grade II showing strong (+3) cytoplasmic positivity for FOXA1, with occasional nuclear labelling. (X200, InsetX400)

Discussion:

In women worldwide, the most common malignant neoplasm is breast cancer, with a frequent risk of 1 out of every 8 women $^{(13)}$. It is the second common cause of malignancy associated death following lung cancer in women $^{(1,2,14,15)}$ with 2,261,419 new cases and 684,996 deaths worldwide in 2020, despite major improvements in terms of prevention, diagnosis and treatment $^{(16)}$.

In Egypt, breast cancer is the first among female cancers as it represents 37% of all female cancers and showed recently an appreciable increase in annual incidence rate thus represents an important public health problem ⁽¹⁶⁾.

Breast carcinoma is considered as a disease in which its clinical development and prognosis are variable. So FOXA1 can be consider as one of the most promising members of molecular and immunohistochemical markers for the evaluation of the behavior of malignancy (11,13).

the present study, the In immunohistochemical expression of FOXA1 was represented as nuclear in normal epithelial cells and cancer cells respectively. On the other hand, nuclear or both nuclear and cytoplasmic FOXA1 immunostaining were identified in the tumour cells after neoadjuvant chemotherapy.

Same results reported by others as; they observed that FOXA1 nuclear staining expression was observed in a few luminal epithelial cells of the normal breast, while FOXA1 expression after neoadjuvant chemotherapy can be identified in cancer cell cytoplasm only or nuclear and cytoplasm ^(18,19).

In the present study, seventy-eight (78) out of one hundred (100) cases 78% showed positive FOXA1 expression. This was in line with previous studies, who found that 92.6%, 85.9%, 84.6%, and 71.2% respectively of the cases expressed FOXA1 ^(11,17-19). On the other hand, others found 43%, 45.7%, 41.5% and 58.9% of cases respectively with positive FOXA1, this may be due to difference in number of cases included in each study and/or difference in scoring method for FOXA1⁽²⁰⁻²³⁾.

In the present work and regarding the pathological response, there was a statistically significant correlation between FOXA1 expression and pathological response ($p<0.019^*$) as out of the seventy-eight (78) FOXA1 positive cases forty-four (44) (56.4%) showed complete pathological response.

In accordance with the results of the current work, many studies showed that expression FOXA1 was positively chemosensitivity correlated and pathological response ⁽¹⁹⁾. Also, recently documented that, high FOXA1 expression was correlated with increased tumor sensitivity to chemotherapeutic agents ^(10,11,24). While, results obtained by others, confirmed that high levels of FOXA1 expression were associated with a low rate of pathological complete response ⁽¹⁸⁾.

Regarding hormonal receptor status (ER and PR), in the present study there was a highly significant association between FOXA1 expression hormonal and positivity receptors $(p=0.002^{\circ})$ and $(p < 0.002^*)$ respectively. Similarly, in the medical literature, most publications report a very strong correlation between FOXA1 expression and that of ER and PR in breast cancers ^(20-23,25), confirmed by two metaanalysis (26,27).

FOXA1 can either stimulate or suppress growth. It works as a stimulator by binding chromatinized DNA, opening the to chromatin, and enhancing (ER) binding to its target genes. FOXA1 does more than just change the way ER works. Additionally, it connects directly to the promoter of the ESR1, which is required for BC cells to produce ER mRNA and protein. Therefore, FOXA1 is necessary for both ER activity and expression. Two potential growth inhibitory repressor mechanisms were discovered: stopping the spread of metastatic disease and differentiating ER pathway regulation ⁽¹⁸⁾. On the other hand, FOXA1 reduced the development of cells and blocked the ER pathway in ER positive cells ⁽²³⁾.

ER is expressed in the majority of breast cancers and is positively correlated with FOXA1 expression, yet its role in breast cancer is less understood ⁽²⁵⁾.

In the current study and in agreement with others, no significant association was detected between Her-2\neu positivity and FOXA1 expression $(p=0.091)^{(10,17,18)}$.

But others reported that, there was a statistically significant association between FOXA1 expression and Her-2\neu negative cases $^{(21,23)}$. This contradiction may be due to difference in cutoff point.

While other study reported that, overexpression of FOXA1 has been demonstrated to be strongly associated with Her-2/neu overexpression breast tumors ⁽¹¹⁾.

In the present study, there was a very high significant association between low-intermediate Ki-67 index and FOXA1 expression ($p=0.001^*$), that is in line with numerous studies, which demonstrated that, FOXA1 expression was negatively correlated with Ki-67 ^(4,28,29).

In this study, clinicopathological evidences have been provided to indicate that FOXA1 expression is associated with good prognosis in breast cancer. Collectively, the significant associations between FOXA1 with complete pathological response, positive hormonal status (ER and PR), low Ki-67; that FOXA1 expression is a marker of good prognostic value. This is supported by other studies (17-23,)

Conclusion:

FOXA1 is a marker of good prognosis in breast cancer.

References:

- 1. World Health Organization. "Suicide worldwide in 2019: global health estimates." (2021).
- 2. Sung H, Ferlay J, Siegel RL, Laversanne M, Soerjomataram I, Jemal A, et al. Global cancer statistics 2020: GLOBOCAN estimates of incidence and mortality worldwide for 36 cancers in 185 countries. CA: a cancer journal for clinicians. 2021 May;71(3):209-49.
- 3. Simpson JF, Gray R, Dressler LG, Cobau CD, Falkson CI, Gilchrist KW, et al. Prognostic value of histologic grade and proliferative activity in axillary node–positive breast cancer: Results from the eastern cooperative oncology group companion study, est 4189. Journal of Clinical Oncology. 2000 May 10;18(10):2059-69.
- 4. Hu Q, Luo Z, Xu T, Zhang JY, Zhu Y, Chen WX, et al. FOXA1: a promising prognostic marker in breast cancer. Asian Pacific Journal of Cancer Prevention. 2014;15(1):11-6.
- Myatt SS, and Lam EW. The emerging roles of forkhead box (Fox) proteins in cancer. Nature Reviews Cancer. 2007 Nov;7(11):847-59.
- Nakshatri H, and Badve S. FOXA1 in breast cancer. Expert reviews in molecular medicine. 2009 Mar;11: e8.
- 7. Xu C, Wei Q, Guo J, Zhou JC, Mei J, Jiang ZN, et al. FOXA1 expression significantly predict response to chemotherapy in estrogen receptor-positive breast cancer patients. Annals of surgical oncology. 2015 Jun; 22:2034-9.
- 8. Horimoto Y, Arakawa A, Harada-Shoji N, Sonoue H, Yoshida Y, Himuro T, et al. Low FOXA1 expression predicts good response to neo-adjuvant chemotherapy resulting in good outcomes for luminal HER2-negative breast cancer cases. British journal of cancer. 2015 Jan;112(2):345-51.
- Kumar, U., Ardasheva, A., Mahmud, Z., Coombes, R. C., and Yagüe, E. FOXA1 is a determinant of drug resistance in breast cancer cells. Breast cancer research and treatment 2021, 186(2), 317-326.
- 10. He, Y., Wang, L., Wei, T., Xiao, Y. T., Sheng, H., Su, H., et al. FOXA1 overexpression suppresses interferon signaling and immune response in cancer. The Journal of clinical investigation 2021, 131(14), e147025.
- 11. Cruz, R. G., Madden, S. F., Brennan, K., and Hopkins, A. M. A transcriptional link between HER2, JAM-A and FOXA1 in breast cancer. Cells 2022, 11(4), 735.
- Kirkpatrick, L., and Feeney, B. A simple guide to IBM SPSS statistics for version 20.0. Student ed. Belmont, Calif.: Wadsworth, Cengage Learning 2013.
- 13. Haseeb, N. The relation of breast cancer tissue and its clinicopathologic factors with

expression of bcl-2 protein. World Bulletin of Public Health 2022, 10, 69-73.

- 14. Bray, F., Ferlay, J., Soerjomataram, I., Siegel, R. L., Torre, L. A., and Jemal, A. Global cancer statistics 2018: GLOBOCAN estimates of incidence and mortality worldwide for 36 cancers in 185 countries. CA: a cancer journal for clinicians 2018, 68(6), 394-424.
- 15.Zafar, F., Sarfraz, T., Tariq, H., Khan, S. A., Jaffar, S. R., and Saadia, A. Nottingham Prognostic Index In Different Age Groups Of Newly Diagnosed Breast Carcinoma Patients And Its Association With Er, Pr And Her-2-Neu Receptor Status. Pakistan Armed Forces Medical Journal 2019, 69(6), 1164-1168.
- 16. National Cancer Institute [NCI]. Cancer pathology registry: A 12-years registry 2000-2011m Cairo university National Cancer Institute, pathology department. UK 2016: NCI.
- 17. Seachrist, D. D., Anstine, L. J., and Keri, R. A. FOXA1: a pioneer of nuclear receptor action in breast cancer. Cancers 2021, 13(20), 5205.
- 18. Metovic, J., Borella, F., D'Alonzo, M., Biglia, N., Mangherini, L., Tampieri, C., et al. FOXA1 in Breast Cancer: A Luminal Marker with Promising Prognostic and Predictive Impact. Cancers (Basel) 2022, 14(19), 4699.
- 19. BenAyed-Guerfali, D., Dabbèche-Bouricha, E., Ayadi, W., Trifa, F., Charfi, S., Khabir, A., et al. Association of FOXA1 and EMT markers (Twist1 and E-cadherin) in breast cancer. Molecular biology reports 2019, 46(3), 3247-3255.
- 20. Dagher, E., Royer, V., Buchet, P., Abadie, J., Loussouarn, D., Campone, M., et al. Androgen receptor and FOXA1 coexpression define a "luminal-AR" subtype of feline mammary carcinomas, spontaneous models of breast cancer. BMC cancer 2019, 19(1), 1267.
- 21. Abelzaher, A. M., Abdelghany, M. E., Abdel Maqsoud, N. M. R., Tawfiq, H. M., and Aref, W. F. Immunohistochemical study of FoxA1 in Invasive Duct Carcinoma of the Breast and Corresponding Lymph Node Metastasis. Minia Journal of Medical Research 2020, 31(4), 268-281.

- 22. Horimoto, Y., Sasahara, N., Sasaki, R., Hlaing, M. T., Sakaguchi, A., Saeki, H., et al. High FOXA1 protein expression might predict late recurrence in patients with estrogen-positive and HER2-negative breast cancer. Breast cancer research and treatment 2020, 183(1), 41-48.
- 23. Mohsin, M. A., and Zayed, K. S. Correlation of FOXA1 protein expression and ER, PR and Her2 expression in breast cancer patients. Journal of Pharmaceutical Negative Results 2022, 13(3), 433-436.
- 24. Kumar, U., Ardasheva, A., Mahmud, Z., Coombes, R. C., and Yagüe, E. FOXA1 is a determinant of drug resistance in breast cancer cells. Breast cancer research and treatment 2021, 186(2), 317-326.
- 25. Rangel, N., Fortunati, N., Osella-Abate, S., Annaratone, L., Isella, C., Catalano, M. G., et al. FOXA1 and AR in invasive breast cancer: new findings on their co-expression and impact on prognosis in ER-positive patients. BMC cancer 2018, 18(1), 703.
- 26.He, K., Zeng, H., Xu, X., Li, A., Cai, Q., and Long, X. Clinicopathological significance of forkhead box protein A1 in breast cancer: A meta-analysis. Experimental and therapeutic medicine 2016, 11(6), 2525-2530.
- 27. Shou, J., Lai, Y., Xu, J., and Huang, J. Prognostic value of FOXA1 in breast cancer: A systematic review and meta-analysis. Breast 2016, 27, 35-43.
- 28. Ijichi, N., Shigekawa, T., Ikeda, K., Horie-Inoue, K., Shimizu, C., Saji, S, et al. Association of double-positive FOXA1 and FOXP1 immunoreactivities with favorable prognosis of tamoxifen-treated breast cancer patients. Hormones & cancer 2012, 3(4), 147-159.
- 29. Hisamatsu, Y., Tokunaga, E., Yamashita, N., Akiyoshi, S., Okada, S., Nakashima, Ym, et al. Impact of FOXA1 expression on the prognosis of patients with hormone receptor-positive breast cancer. Annals of surgical oncology 2012, 19(4), 1145-1152.

To cite this article: Abd Ellatif M. Elbalshy, Nihal S. Zafer, Ashgan Abo Sarha, Naglaa M.Elshazly. Assessment of Prognostic Value FOXA1 Expression in Breast Carcinoma after Neoadjuvant Chemotherapy: Immunohistochemically Study. BMFJ 2024;41(6):50-59.