

Comparative Study between Rubber Band Ligation versus Conventional Hemorrhoidectomy

Atef Abd Elghany Salem, Ahmed M. Nowar, Ahmed M. Salama, Ahmed S. abdelmonaem

Department of surgery, Benha faculty of medicine, Benha University, Egypt.

Correspondence to: Ahmed M. Salama, Department of surgery, Benha faculty of medicine, Benha University, Egypt.

Email:

amssharp@yahoo.com

Received: 18 August 2022

Accepted: 7 November 2022

Abstract

Background: Hemorrhoids are distal displacement and prolapse of the hemorrhoidal cushions, distension of the hemorrhoidal arteriovenous anastomosis, or dilation of the veins of the internal hemorrhoidal venous plexus resulting from deterioration of anchoring connective tissue. Aim of this study is to compare between rubber band ligation & conventional hemorrhoidectomy in treatment of second and third degree hemorrhoids regarding feasibility, operative time, learning curve, recurrence and outcome. Methodology: This study was conducted in general surgery department -Benha University Hospital on 60 patients with second and third degree hemorrhoids. Patients were randomized by card system into two groups. Group A: 30 patients underwent rubber band ligation. Group B: 30 patients underwent conventional hemorrhoidectomy. Results: The rubber bands ligation was associated with short operative time (5-12) minutes, mild intraoperative and postoperative bleeding, less incidence of

urine retentions, mild postoperative pain, short time of healing (14-21) days, less postoperative stenosis and less recurrence. **Conclusion**: Comparing conventional hemorrhoidectomy with rubber bands ligation, the former technique is associated with shorter operative time, less intraand post-operative bleeding, lower incidence of urine retentions, milder postoperative pain and short time of healing.

Key-words: hemorrhoids, rubber band, anal canal

Abbreviations: RBL; Rubber band ligation, VAS; visual analog scale

Introduction

Hemorrhoids are distal displacement and prolapse of the hemorrhoidal cushions¹. prevalence of hemorrhoids The is extremely high in Western and other $societies^2$. industrialized Common symptoms include rectal bleeding, itching, swelling, anal discomfort, and pain³. Surgical treatment of hemorrhoids is either non-invasive (as sclerotherapy, rubber band ligation (RBL), cryosurgery, infrared coagulation, laser coagulation and anal invasive dilatation) or (as closed hemorrhoidectomy, submucosal hemorrhoidectomy, whitehead operation stapled hemorrhoidopexy). and Complications such as pain, anal stricture, and incontinence may develop⁴. RBL is cost-effective, safe and commonly used treatment for internal hemorrhoids⁵.

Patients and methods

Our prospective comparative study was conducted in General Surgery Department of Benha University Hospital during the period from January 2017 to June 2019, after an approval from the research ethics committee in Benha Faculty of Medicine and all patients signed informed consents prior to the study.

Sixty patients with piles were recruited from the outpatient clinic of Benha University hospital. Our inclusion criteria included patients with second degree piles after failure of medical treatment or those with third degree piles.

Patients with either first and fourth degree piles, or anal fissure, or underwent previous any anal operation were excluded from the study

Preoperative assessment in the form of history taking, general and local examination of perineum and anal canal and laboratory work up were done.

Methods:

Patients included in our study were randomized by card system into two groups: **Group** (**A**): Patients were treated by rubber band ligation and **Group** (**B**): Patients were treated by conventional hemorrhoidectomy.

Preparation of the patient were done by an enema four hours before the procedure and local anesthesia was used (Emla 5% cream) ten minutes before procedure.

Technique of rubber band ligation:

• The procedure was performed through the proctoscope, which was inserted and placed about 1-2 cm. above the dentate line using K-Y gel as lubricant (**Figure 1**).

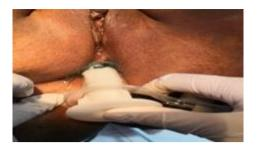

• The hemorrhoidal cushion was sucked into the lumen of the disposable hemorrhoid ligator.

• It was important that patient experience no pain when the cushion was sucked; but, if pain was experienced, the cup was placed in a more proximal position.

• The tissue was drawn into the drum until it was taut, and the trigger was released, expelling two rubber O-rings with an inner diameter of about 1 mm around the base of hemorrhoid (**Figure 2**). When the rings were in place the proctoscope was withdrawn.



• By the end of the procedure, each patient was kept in the outpatient clinic and was observed for one to two hours following the procedure, in order to detect any early complication as hemorrhage and pain.

• Patients were discharged after one hour with analgesic, (Diclofenac sodium) once and mild laxative to softening the stool (agiolax sachets) and patients were instructed to avoid straining.

• Patients were then asked to return to the outpatient clinic for follow up at after two weeks, one month and six months then through telephone call after one year.

Technique of conventional hemorrhoidectomy:

Either spinal anesthesia or general anesthesia was used. Then the patient was placed in lithotomy position.

The anal canal was gently dilated then a proctoscope was inserted to identify the site or three principle haemorrhoids. Artery forceps were then applied to each pile and to the skin adjacent to the haemorrhoids (**Figure 3**).

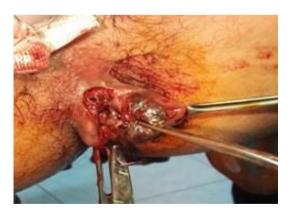

The artery forceps holding the hemorrhoids and its adjacent skin was grasped in the left hand. V-shaped incision was made in the surrounding perianal skin with a scalpel. The cut was deepened toward the anal canal to reveal the lower fibers of the internal anal sphincter which was gently swept away with a tissue forceps from the hemorrhoids (**Figure 4**).

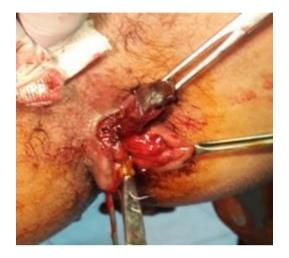

Then, dissection was continued by diathermy up to the pedicle which was transfixed using zero vicryl suture **Figure** (5).

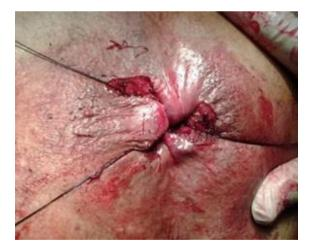

The scissor was used to excise the hemorrhoidal tissue within the anal canal. Each hemorrhoid was dealt with in the same manner. A well-established skin bridges between each V-shaped segment of excised skin must be remained.

Postoperative follow up:

Postoperative analgesia in the form of 100 mg diclofenac intravenous drip for three days was administered for group B. Also, antibiotic and laxatives were prescribed regularly for all patients. Other local pain killer ointment for perianal application was given postoperatively. Extra need for analgesia was documented.

Patients were followed-up, one and two weeks after the operation by defined guidelines in order to detect any complications attributed to the operation and to assess the patients' well-being. Pain, as a main preoperative discomfort in our patients, was determined using a visual analog pain scale ranging from 0 to 10. A score >7 was considered as "severe pain," a score between 4 and 7 was considered "moderate pain," and a score <4 was considered as "mild pain."

Statistical analysis:

This statistical analysis was conducted using STATA/SE 11.2 for Windows (STATA Corporation, College Station, Texas). The collected data were summarized in terms of mean ± Standard Deviation (SD) and range for quantitative data and frequency and percentage for qualitative data. Comparisons between the different study groups were carried out using the test of proportion (Z-test) to compare two proportions. The Fisher Exact test was used to compare more than two proportions. Comparisons between paired proportions were carried out using the Exact McNemar The test. corresponding P-values were obtained. A P-value < 0.05 was considered statistically significant (S), a P-value < 0.001 was considered statistically highly significant (HS), while a P-value > 0.05 was considered statistically non-significant.

Results

This study was conducted in the General Surgery Department of Benha University Hospital on 60 patients with second and third degree hemorrhoids. Patients were randomized by card system into two groups

- **Group A:** 30 patients underwent rubber band ligation.
- **Group B:** 30 patients underwent conventional hemorrhoidectomy.

There were no significant differences between both groups as regard age and gender (table 1) There was no significant difference between both groups as regard pre-operative bleeding scale (p= 0.792). Mean operative time was significantly higher in group B (35 minutes) compared to group A (7 minutes) (*p* < 0.001, *table 2*). Intraoperative blood loss was significantly higher in group B (100.0%) compared to group A (26.7%) (p < 0.001). In those experienced blood loss, mean amount of blood loss was significantly higher in group B (100 cc) compared to group A (14 cc) (p < 0.001). Median post-operative VAS was significantly higher in group B (8) compared to group A (0). In group B, VAS ranged from 6 to 10 while, in group A, it ranged from 0 to 2 (p < 0.001). Use of analgesics was significantly higher in group B (100.0%) compared to group A (66.7%) (*p* =0.001). Morphine use was significantly higher in group B (80.0) compared to group A (0.0%) (p < 0.001) (*table 3*).

Post-operative bleeding scale was significantly different between both groups. 40.0% in group B showed blood with stools most of the time compared to 0.0% in group A. 13.3% of group B passed blood alone compared to 0.0% in group A (*p*<0.001) (table *4*). As regards complications Urine retention was significantly higher in group B (46.7%) compared to group A (0.0%). P value was <0.001. Anal discharge was significantly higher in group B (100.0%) compared to group A (20.0%)(p < 0.001). There were no significant differences between both groups as regard anal stenosis (*table 5*). As regards patients' satisfactions, mean percent satisfaction was significantly higher in group A (91.0%) compared to group B (68.0%) (*p*<0.001)

		Group A (n = 30)	Group B (n = 30)	P value
Age (years)	Mean ±SD	40 ± 14	43 ±18	0.603
Gender	Males n (%)	12 (40.0)	14 (46.7)	0.602
	Females n (%)	18 (60.0)	16 (53.3)	

 Table (1) Demographic characteristics in both groups

Table (2) Operative time in both groups

		Group A (n = 30)	Group B (n = 30)	P value
Operative time (min)	Mean ±SD	7 ±2	35 ±7	<0.001

Table (3) Frequency distribution of analgesics use in both groups

		Group A (n = 30)	Group B (n = 30)	P value
Analgesic need	Yes n (%)	20 (66.7)	30 (100.0)	0.001
Morphine use	Yes n (%)	0 (0.0)	24 (80.0)	< 0.001

			Group A (n = 30)	Group B (n = 30)	P value
Bleeding scale	No bleeding	n (%)	14 (46.7)	0 (0.0)	<0.001
	Streaks with stool less than half of the time	n (%)	16 (53.3)	14 (46.7)	
	Blood with stool most of time	n (%)	0 (0.0)	12 (40.0)	
	Blood alone	n (%)	0 (0.0)	4 (13.3)	

Table (5) Frequency distribution of complications in both groups

		Group A (n = 30)	Group B (n = 30)	P value
Urine retention	Yes	0 (0.0)	14 (46.7)	< 0.001
Anal discharge	Yes	6 (20.0)	30 (100.0)	< 0.001
Anal stenosis	Yes	0 (0.0)	2 (6.7)	0.492

Discussion

Hemorrhoidal cushions are anatomical structures present from early embryonic life, which play an important role in accomplishing anal continence 6 .

The presence of hemorrhoids is not in itself an indication for treatment, which must be aimed at symptomatic relief and the correction of anatomic deformity. Both of the above are achieved by means of conservative or surgical ones which include as in sclerotherapy, cryotherapy, photocoagulation and laser; or tissue fixation and excision as in rubber bands ligation) 7 .

Excisional hemorrhoidectomy (Milligan-Morgan) is the standard procedure in the operative management of hemorrhoids, but, it is always associated with sever postoperative pain, long hospital stay and takes long time of healing ⁸.

Nowadays, rubber band ligation (RBL) is one of most widely used procedure, and it offers the possibility to resolve hemorrhoidal disease without the need of hospitalization or anesthesia, and with low incidence of complication when compared to conventional surgery ⁹.

This study was conducted to compare the results of rubber band ligation hemorrhoidectomy versus conventional Milligan-Morgan hemorrhoidectomy.

In our study there was no significant difference between both studied groups regarding the preoperative data. So, the correlation between the two groups could reflect the actual different between both groups.

As regard the operative time, this study found that the mean operative time was significantly higher in conventional hemorrhoidectomy group (35 minutes) compared to the rubber banding group (7 minutes) as reported by researchers ⁹.

The present study found significant difference between the two studied groups in the intraoperative blood loss, as it was significantly higher in group B (100.0%) compared to group A (26.7%). This was in accordance to others 10 .

In our study RBL was performed under local anesthesia as in **Goklap** et al. study ¹¹ which recommend local anesthesia with RBL, as it significantly reduce the pain.

In our study, pain was experienced by all patients of conventional hemorrhoidectomy.

It was reported¹² that postoperative pain in 75% of cases, with 70% requiring repeated injection. In another study¹³ it was suggested that pain after conventional hemorrhoidectomy can be reduced by anal dilation and sphincterotomy.

In our study, postoperative pain occurred in 35% of cases in RBL group. Pain in 32% of patients with triple rubber band ligation was reported¹⁴. This was attributed to pain in rubber banding below dentate line ¹⁴. RBL with infrared therapy was compared¹⁵. They reported more pain with RBL but less chance of recurrence¹⁵. Severe pain in 7.5 of cases was reported and the contributors in this study recommended injection of local injection of local anesthetic solution into hemorrhoids bundle¹⁶. Other studies reported pain in 25% of patient with RBL 17

In our study, postoperative bleeding occurred in 40.0% out of 30 patients who underwent conventional hemorrhoidectomy; all of them responded to conservative measures. A study reported bleeding in 25% of patient with conventional hemorrhoidectomy group ¹⁸ while others reported bleeding in 2.8% of patient ¹⁹ and still in another study ²⁰ only 1% bleeding was reported.

In our study, the RBL group their mean hospital stay was three hours, while in

Milligan-Morgan group the mean hospital stay was 60.65 hours. The average stay for RBL was claimed to be one to two days while in conventional hemorrhoidectomy group it was one to four days ²¹.

Urinary retention was detected in 46% of conventional hemorrhoidectomy group. Postoperative urine retention was said to occur in 20% of patient ²², while in a different study the postoperative retention of urine was reported to occur in 15% of patients ²³.

It was reported also that the complication rate after RBL was relatively low (4.2%) where most of the complications were minor and self-limiting. Only 1.2% of the patient had severe complications that required hospitalization ²⁴. It was found that the majority of cases can be successfully managed by banding, as 83% the patients were symptom free or improved without any medical help²⁵. It was concluded that RBL and hemorrhoidectomy were both equally in controlling symptomatic prolapse but RBL was associated with increased incidence of recurrent bleeding 26 . **O**' Regan also reported excellent results with no bleeding with a disposable RBL device 27.

In present series, 90% and 85% of the patients of Milligan- Morgan hemorrhoidectomy and rubber band group

have good improvement respectively. It was reported that 97% improvement after rubber band ligation (91%) patients was asymptomatic and 6% improved) and 3% had no improvement at all ²⁸. It was reported by a group of researchers that from one to three years after initial procedure, 82.2% of patient were either symptom free or improved and don not need any medical treatment⁹. A group of scientists reported control of bleeding in 93% and prolapse in 91% of patient after RBL ²³. It was reported that RBL is an effective therapy that controls pain. bleeding, itching and discharge, however, recurrence rate may be as high as 68% at four or five years of follow up and symptoms usually respond to repeated ligation but only 10% of such patients excisional require hemorrhoidectomy^{25 & 29.}

In our study there was significant difference in patient's satisfaction between RBL groups and Milligan- Morgan group. It was proved in his study that 82% of patients with 1st and 2nd degree hemorrhoids were satisfied while 86% of patients with 3rd degree hemorrhoid were satisfied ²⁵. **Watson & co-workers** in their study of 183 cases of band ligation found that only 15% of cases were unsatisfied ³⁰. Some other researchers reported that in their study 98 cases of band ligation 75.5% of patients were satisfied ²⁰.

Conclusion:

Comparing conventional hemorrhoidectomy with rubber bands ligation, the former technique is associated with shorter operative time, less intra- and post-operative bleeding, lower incidence of urine retentions, milder postoperative pain and short time of healing.

References:

- Ganz RA. The evaluation and treatment of hemorrhoids: A guide for the gastroenterologist. Clin Gastroenterol Hepatol 2013; 11:593–603.
- Riss S, Weiser FA, Schwameis K, Riss T, Mittlböck M, Steiner G. The prevalence of hemorrhoids in adults. Int J Colorectal Dis. 2012; 27:215–20.
- **3-** Riss S, Weiser FA, Riss T, Schwameis K, Stift A. Haemorrhoids and quality of life. Colorectal is. 2011; 13: e48–52.
- Yang HK. Nonsurgical treatment of hemorrhoids. Hemorrhoids 2014; 47–63.
- 5- Linares S, Gómez P, Mendoza O, Herrerías G. Effectiveness of hemorrhoidal treatment by rubber band ligation and infrared photocoagulation. Esp Enferm Dig. 2001; 93(4):238–47.
- 6- Corman ML Hemorrhoids. In: Corman ML, Editors, Colon and Rectal Surgery Philadelphia. Lippinocott Raven 2005; 147-205.
- 7- Komborozos VA, Skrekkas GJ, Pissiotis CA Rubber band ligation in symptomatic internal hemorrhoids result of 500 cases. Dig Surs 2000; 17:71-76.
- 8- Palimento D, Picchoi M, and Altasaaio U Stapled & open hemorrhoidectomy: Randomized control trial of early result. Worled J Surg. 2007; 32:203.
- 9- Benzoni E, Milan E, Cerato F, Narisetti P Second degree hemorrhoids: Patient satisfaction, immediate and long-term results of rubber band ligation treatment. Minerva Chir 2006; 61:119-124.

- **10-** Bursics A, Weltner TCF, Lubowski DZ Anorectal physiological changes after rubber band ligation and closed hemorrhoidectomy. Colorectal Disease 2004; 6:58-61.
- **11-** Gokalp A, Baskonus I, Maraican G A prospective randomized study of local anesthesia injection after multiple rubber band ligation of hemorrhoids Chir Italy (abstract) 2003; 55:213-217.
- 12- Wang JY, Chang-Chein CR, Chen JS The role of laser in hemorrhoidectomy. Dis Colon Rectum 1991; 5:113-116.
- 13- Johnson C. Use of the LigaSure vessel sealing system in bloodless hemorrhoidectomy. Innovations That Work. 2000; 7 :320-325.
- 14- Law WL, Chu KW Triple rubber band ligation for hemorrhoids: prospective randomized trial of use of local anesthetic injection. Dis Colon Rectum 1999; 42:363-366.
- **15-** Gupta PJ. Radiofrequency coagulation versus rubber bands ligation in early hemorrhoids. Medicina 2003; 40: 232-7.
- **16-** Tichikow C, Hass PA and Fox TA injection of a local anesthetic solution into hemorrhoidal bundle following rubber band ligation. Dis Colon Rectum 1992; 25:62-63.
- 17- Wehrmann T, Riphaus A, Feinsten J, Stergiou N Hemorrhoidal elastic band ligation with flexible videoendoscopes: a prospective randomized comparison with the conventional technique that uses rigid proctoscopes. Gastrointest Endosc. 2004; 60:191-195.
- 18- Sheikh AR and Ahmed I Comparative study of hemorrhoidectomy with rubber band ligation for 2nd and 3rd degree hemorrhoids. Pak J Med Sci 1998; 12:39-45.
- **19-** Lyer ES, King TM, Nicholls RJ Complications of rubber bands Ligation Br. J Surg 2004; 60:522-524.
- **20-** Kumar N, Paulvannan S, Billings PJ Rubber band ligation of hemorrhoids in the outpatient clinic. Ann R Coll Surg. Engl. 2003; 48:172-174.
- **21-** Marques CF, Nahas SC, Sobrado CW, Kiss DR Early result of the treatment of internal hemorrhoids disease by infrared coagulation and elastic banding a prospective randomized cross-over trial. Tech Coloproct 2006; 10:312-317.
- 22- Uba AF, Obekpa PO, and Ardill W Open vs. Closed hemorrhoidectomy. Niger Postgrad Med J 2004; 11:79-83.

- 23- Su MY, Chiu CT Wu CS, H0 YP, Lien JM Endoscopic hemorrhoidal ligation of symptomatic internal hemorrhoids. Gastrointest Endosc 2003; 58:871-874.
- 24- Komborozos VA, Skrekkas GJ, Pissiotis CA Rubber band ligation in symptomatic internal hemorrhoids result of 500 cases. Dig Surs 2000; 17:71-76.
- **25-** Thomson WHF hemorrhoidectomy for thrombosed external hemorrhoids. Am Fam Physician 2006; 65:1629-1632.
- **26-** peng BC, Jayane DG, and Ho YH randomized trial of rubber band ligation vs. stapled hemorrhoidectomy for prolapse piles. Dis Colon Rectum 2003; 46:291-297.
- 27- O' Regan PJ Disposable device and a minimally invasive technique for rubber band

ligation of heamorrhoids. Dis Colon Rectum 1999; 42:683-685.

- 28- Linag CL, King TM, Chen CH Rubber band ligation in the management of hemorrhoids. Zhonghua Yi Xue Za Zhi Taipei 1993; 51:123-127.
- 29- Fakuda A, Kajiyama T, Arakawa 11, Kishimoto II Retroflexed endoscopic multiple band ligation of symptomatic internal hemorrhoids. Gastrointest Endosc 2004; 59:380-384.
- **30-** Watson NF, Liptrott S, Maxwell-Armstrong CA A prospective audit of early pain and patient satisfaction following outpatient band ligation of hemorrhoids. Ann R Coll Surg Engl 2006; 88:275-279.

To cite this article: Atef Abd Elghany Salem, Ahmed M. Nowar, Ahmed M. Salama, Ahmed S. abdelmonaem. Comparative Study between Rubber Band Ligation versus Conventional Hemorrhoidectomy. BMFJ 2023;40(1)12-22.

comparison between RBL and surgical hemorroidectomy, 2023